CARDIAC MUSCLE CELLS

- One nucleus at the center
- Lot of mitochondria
- Actin and myosin filaments
- Well developed cell adhesion complexes (*discus intercalaris* = *Eberth's line: fasciae adherentes; macula adherens; gap junctions*): fast conduction
- Long-lived cells
- No regeneration

TYPES OF STRIATED MUSCLE II.

- *Cardiac muscle*
(arrows: Eberth's lines)



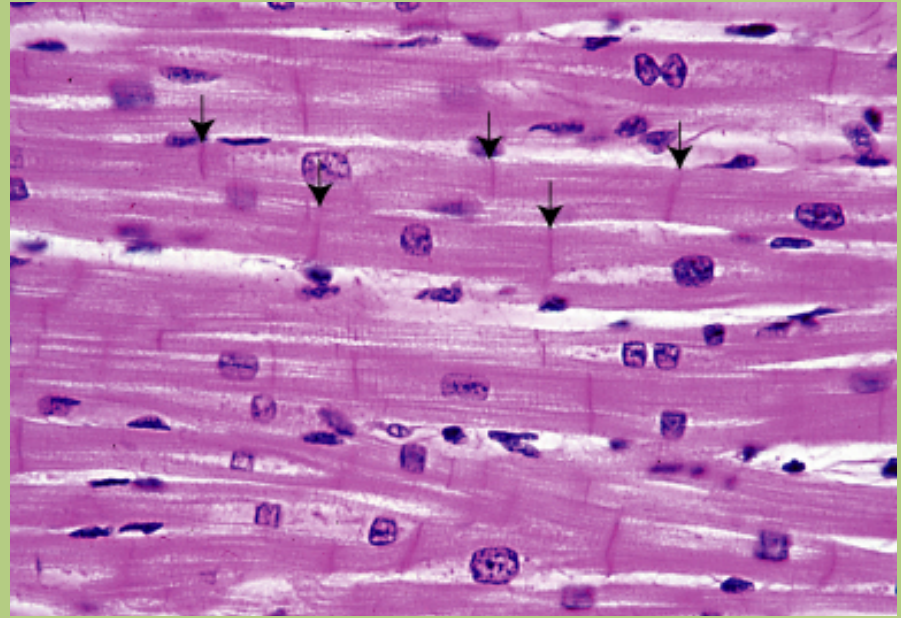

- *Visceral striated muscle*
(tongue)

